



6th Advanced Course on Knee Surgery

January 31st – February 5th, 2016 Val d'Isère - France

www.kneecourse.com

Extensor mechanism avulsions

Burt Klos

ICONE

The Netherlands



Quad tendon injury

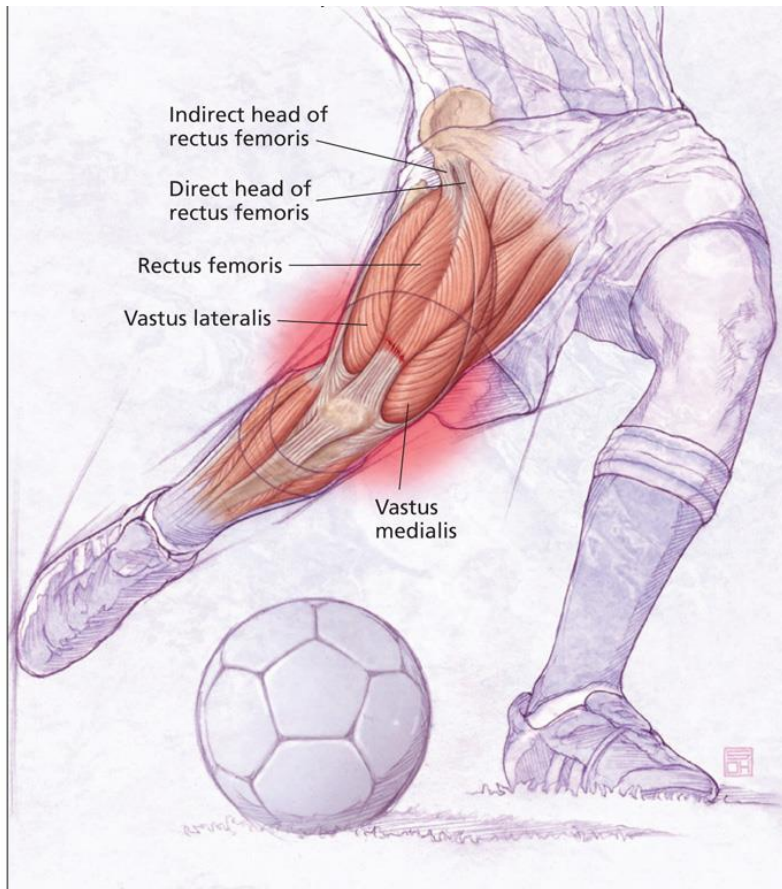

Quad tendon

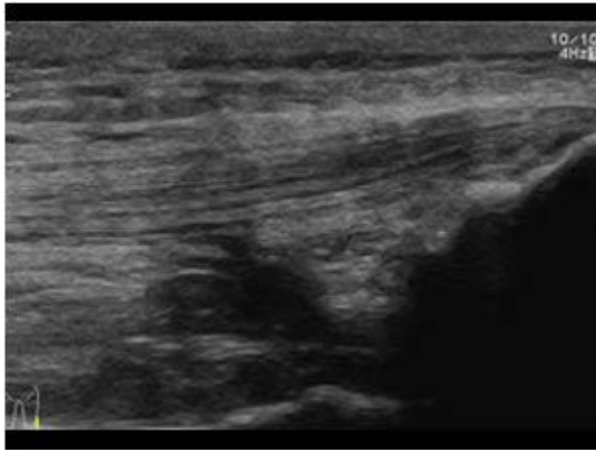

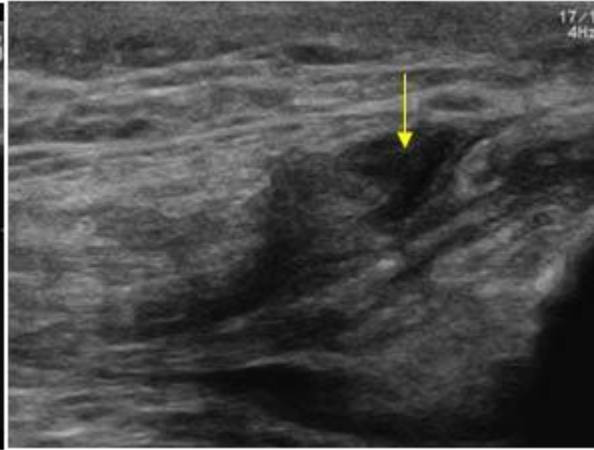

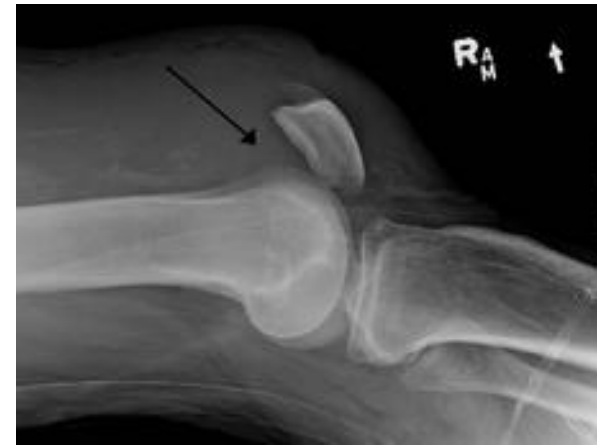

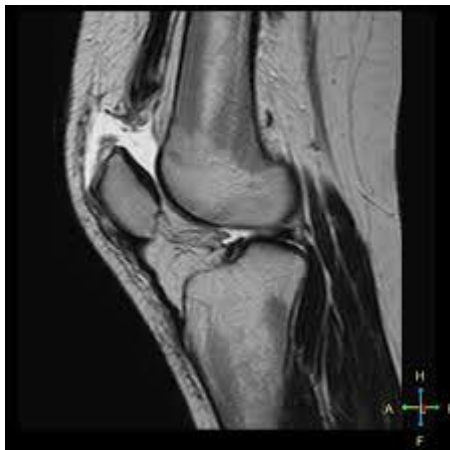

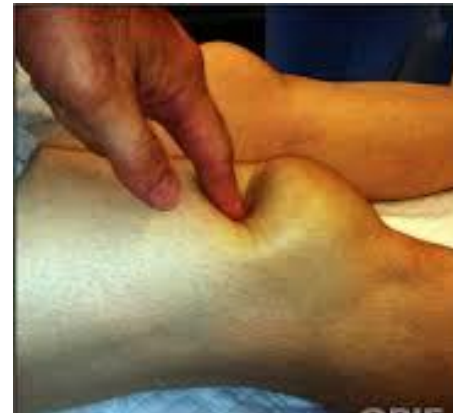

Bone lesions

- Second fracture
- Tibia plateau lateral posterior avulsion
- Impaction LFC

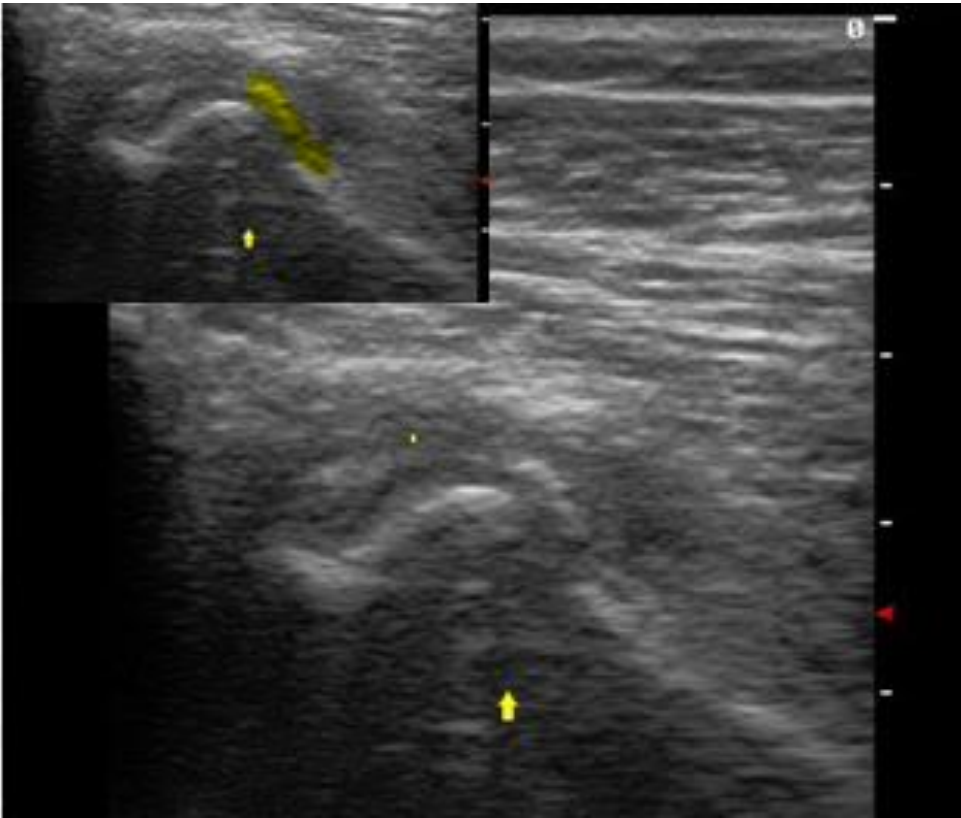

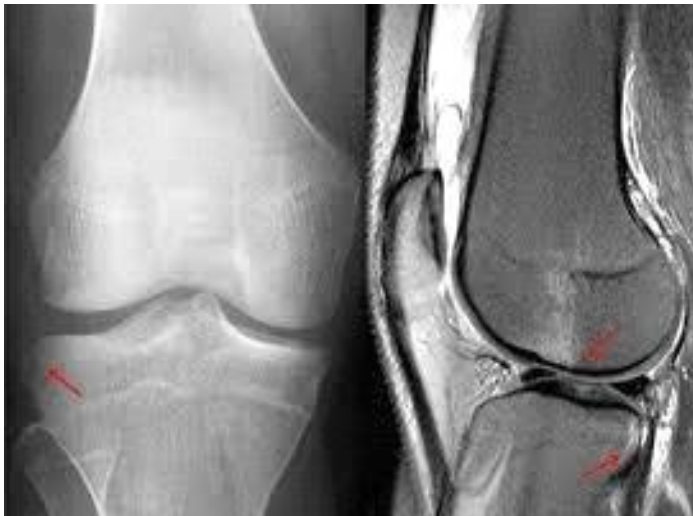

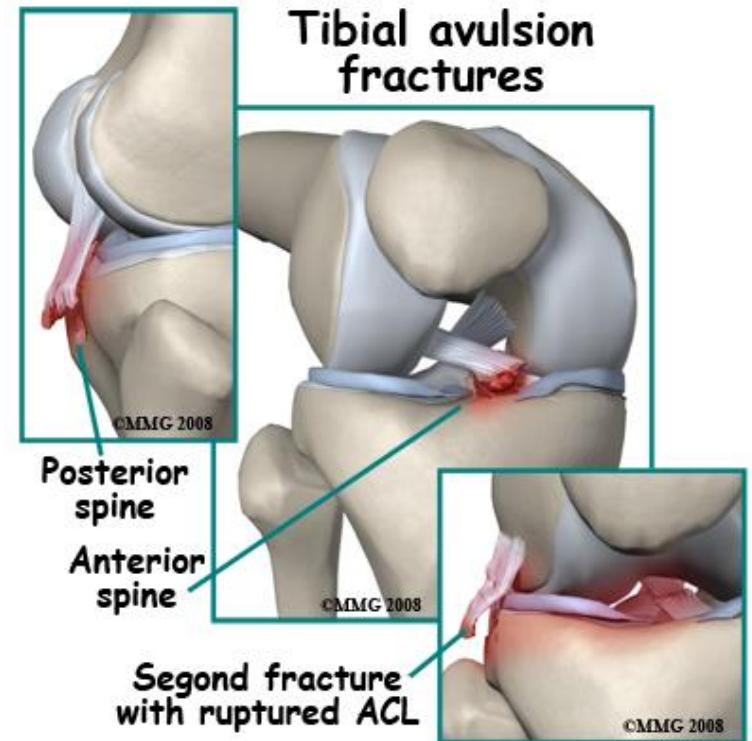

Doppler ultrasound inflammation

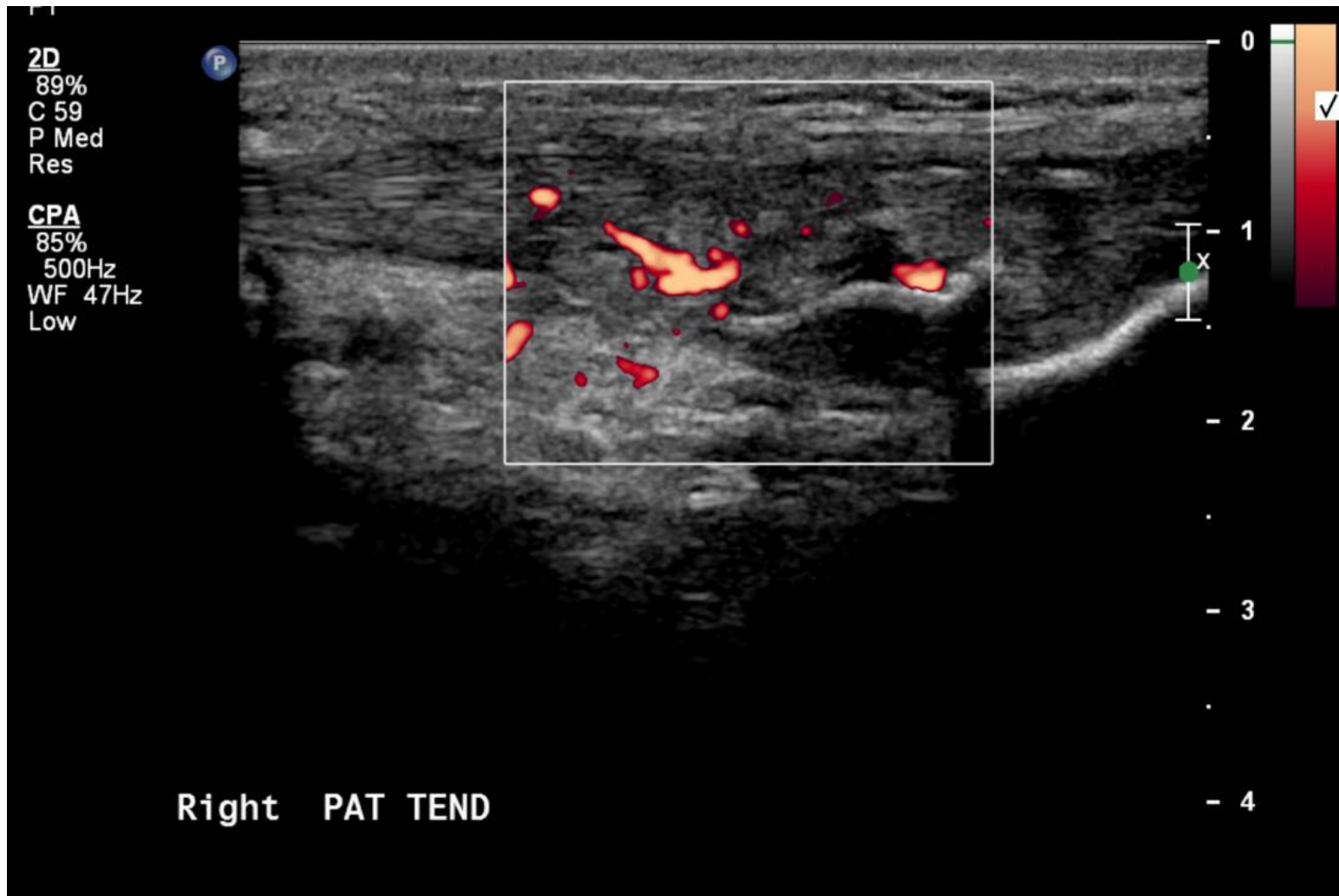

Patella tendon

Sinding Larsen Johansson disease in
a 13 year old boy



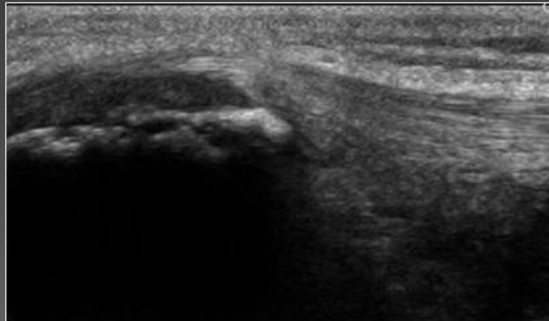

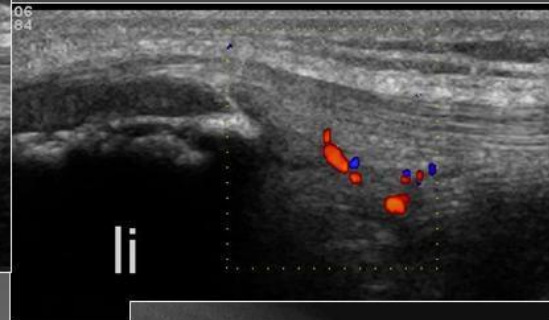

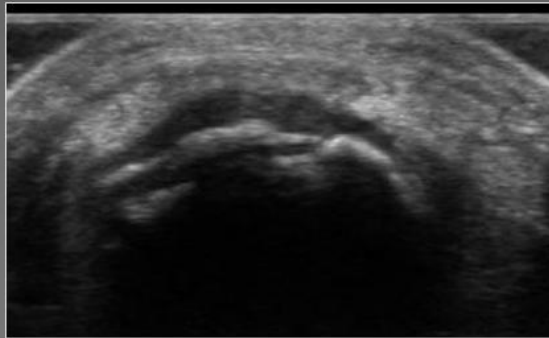

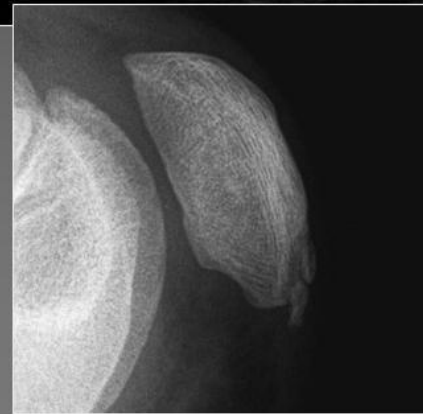

Patella tendon reconstruction



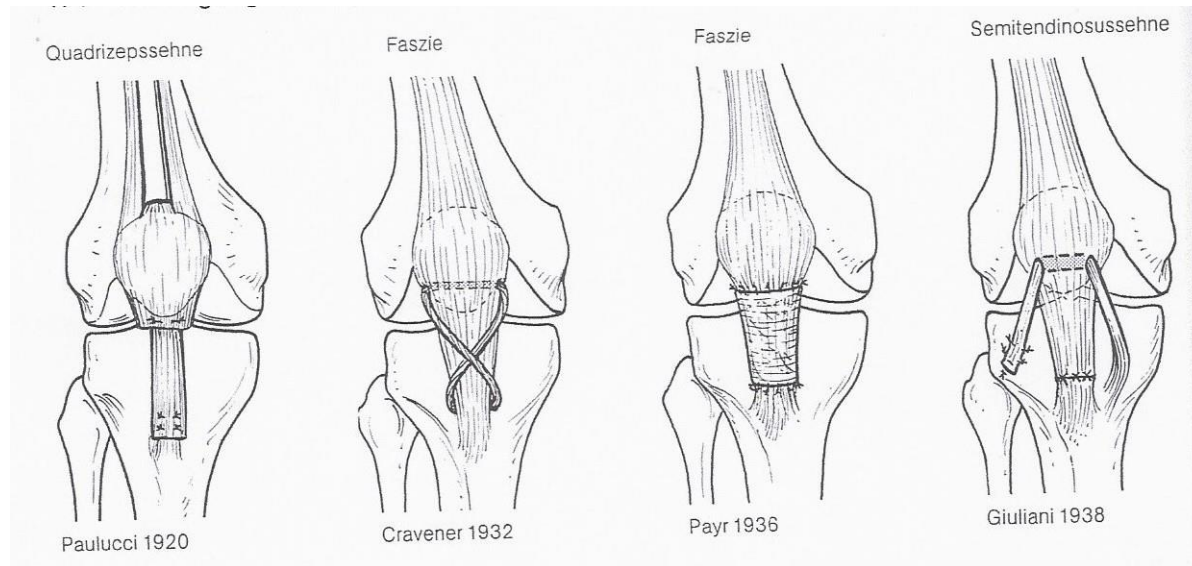

Patella tendon reconstruction



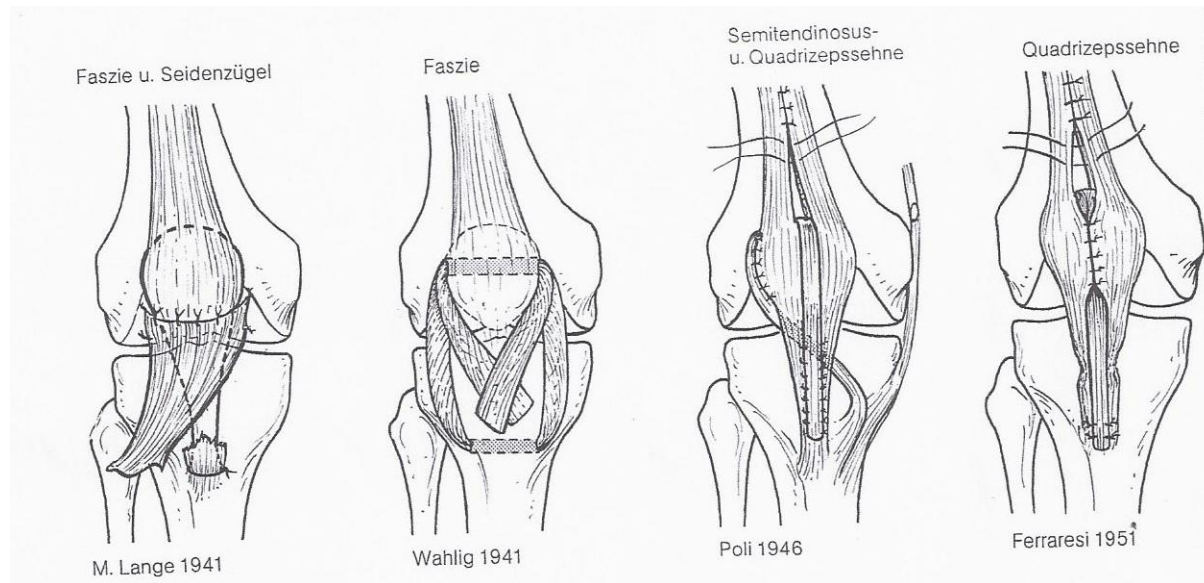

Patella tendon reconstruction 3



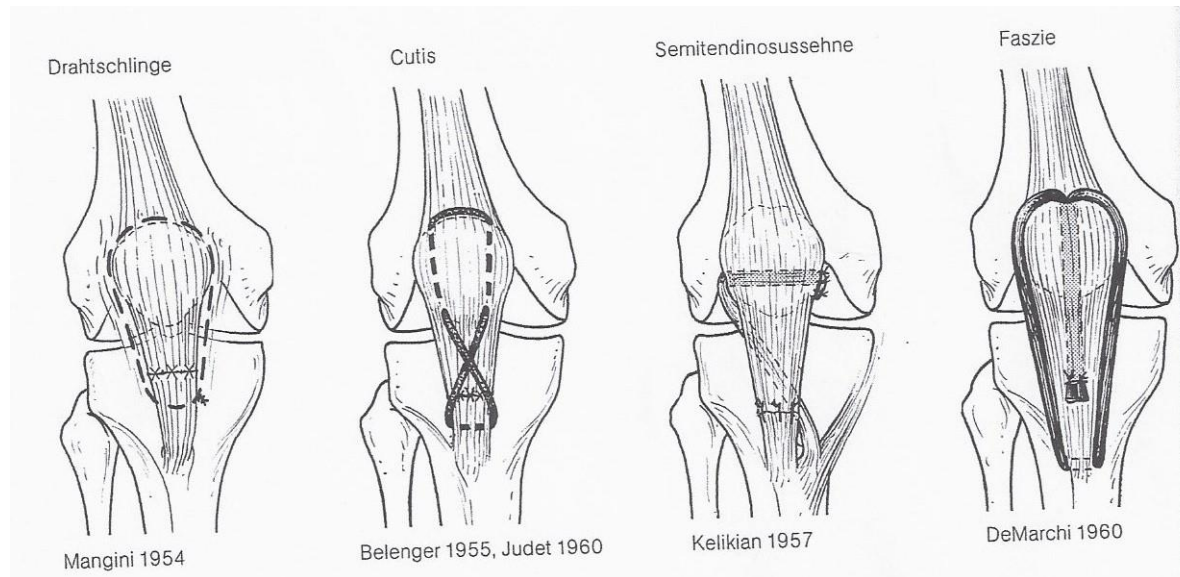

Patella tendon repair

